INVESTIGATING THE CORE AND THE CAUSE!

Oral Medicine and Radiology department of Chettinad Dental College is well-equipped with instruments that are used for extended diagnostic purposes and helped with our patients' successful prognoses.

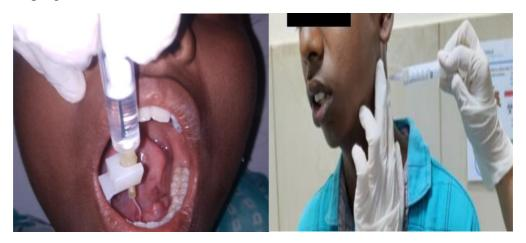

Fine Needle Aspiration Cytology

USG GUIDED FNAC

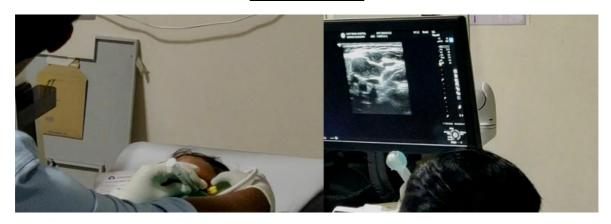

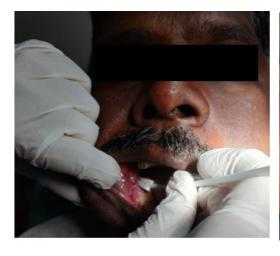



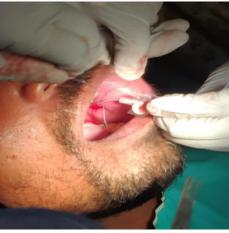

Cannula placement of left stensen's duct

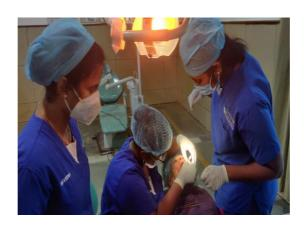

NASAL ENDOSCOPY

